

## Foundations EKG II - Unit 7, Case 26

54 y/o F with no PMH presents for syncope. She is currently asymptomatic.

HR: 70	BP: 119/64
RR: 12	O2 Sat: 99%

What is your interpretation of the EKG?	
History/Clinical Picture	
Rate	
Rhythm	What part of the conduction system Is affected in this EKG?
Axis	
P Waves	
Q/R/S Waves	What is the clinical significance of this EKG finding?
T Waves	
U Waves	
PR Interval	
QRS Width	
ST Segment	
QT Interval	

## **Triage EKG**

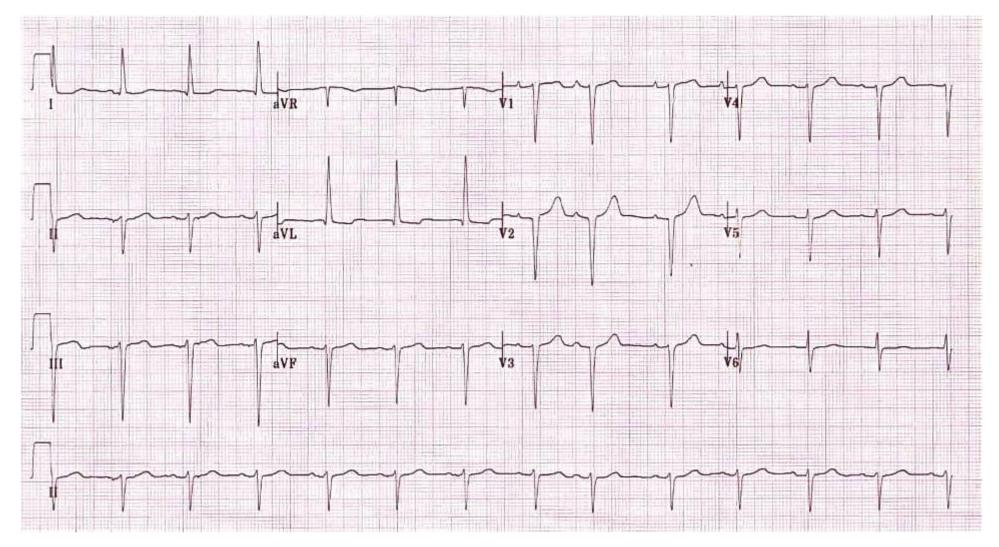

Courtesy of Edward Burns of Life in the Fast Lane

Creative Commons License