## Foundations EKG I - Unit 3, Case 12

16 yoF with no known PMH presents for chest pain, palpitations and pre-syncope with exertion that has been worsening over the last 3 months. On exam she has a 3/6 systolic murmur.

| HR: 75 | BP: 100/60  |
|--------|-------------|
| RR: 14 | O2 Sat: 99% |



## What is your interpretation of the EKG?

| History/Clinical Picture |   |
|--------------------------|---|
| Rate                     |   |
| Rhythm                   | Putting the clinical situation together with the ECG findings, what do you think is going on with this patient? |
| Axis                     |   |
|                          |   |
| P Waves                  |   |
| Q/R/S Waves              | How would you manage and disposition this patient?  |
| T Waves                  |   |
| U Waves                  |   |
|                          |   |
| PR Interval              |   |
| QRS Width                |   |
| ST Segment               |   |
| QT Interval              |   |
|                          |   |

## **Triage EKG**

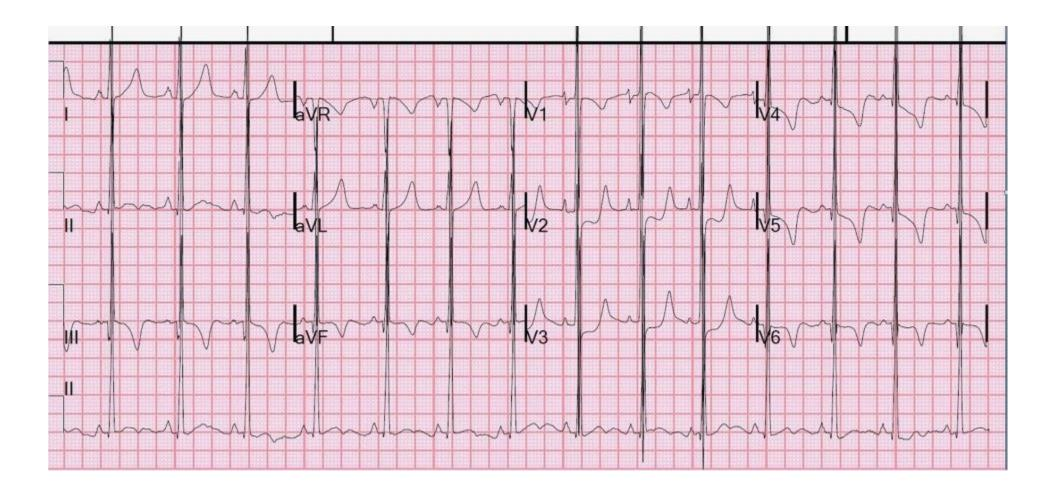

Courtesy of Steve Smith of <u>Dr. Smith's ECG Blog</u>